

# Module 6 LO6

## Lower Limb: Thigh

Dr. Lisa Brinn

[lbrinn@fiu.edu](mailto:lbrinn@fiu.edu)

# 6. Femur



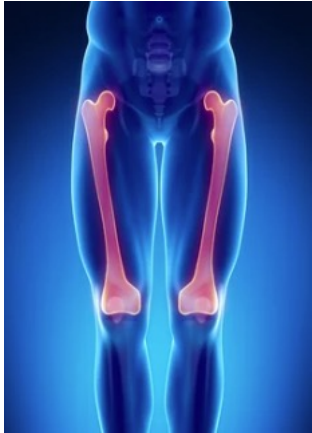

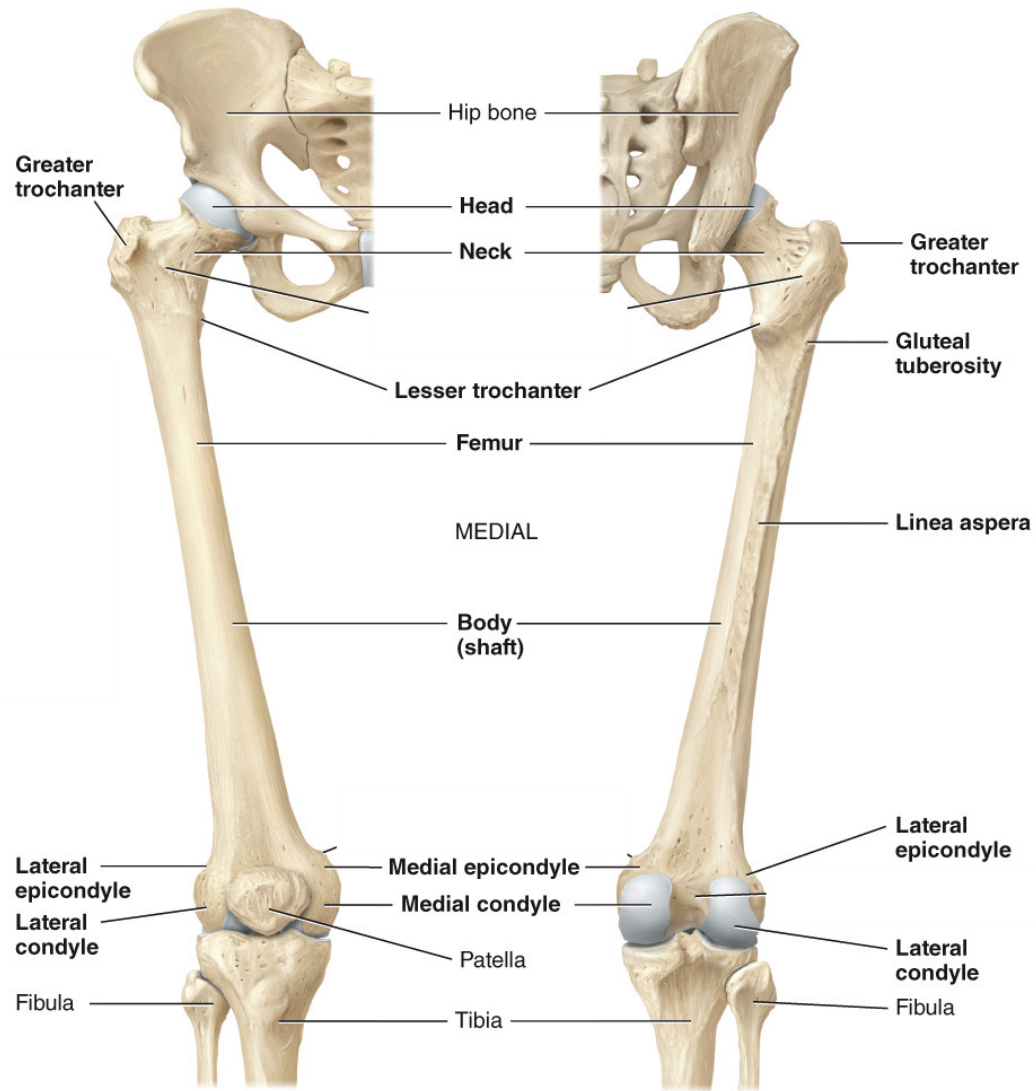

# Right Femur Bone Features



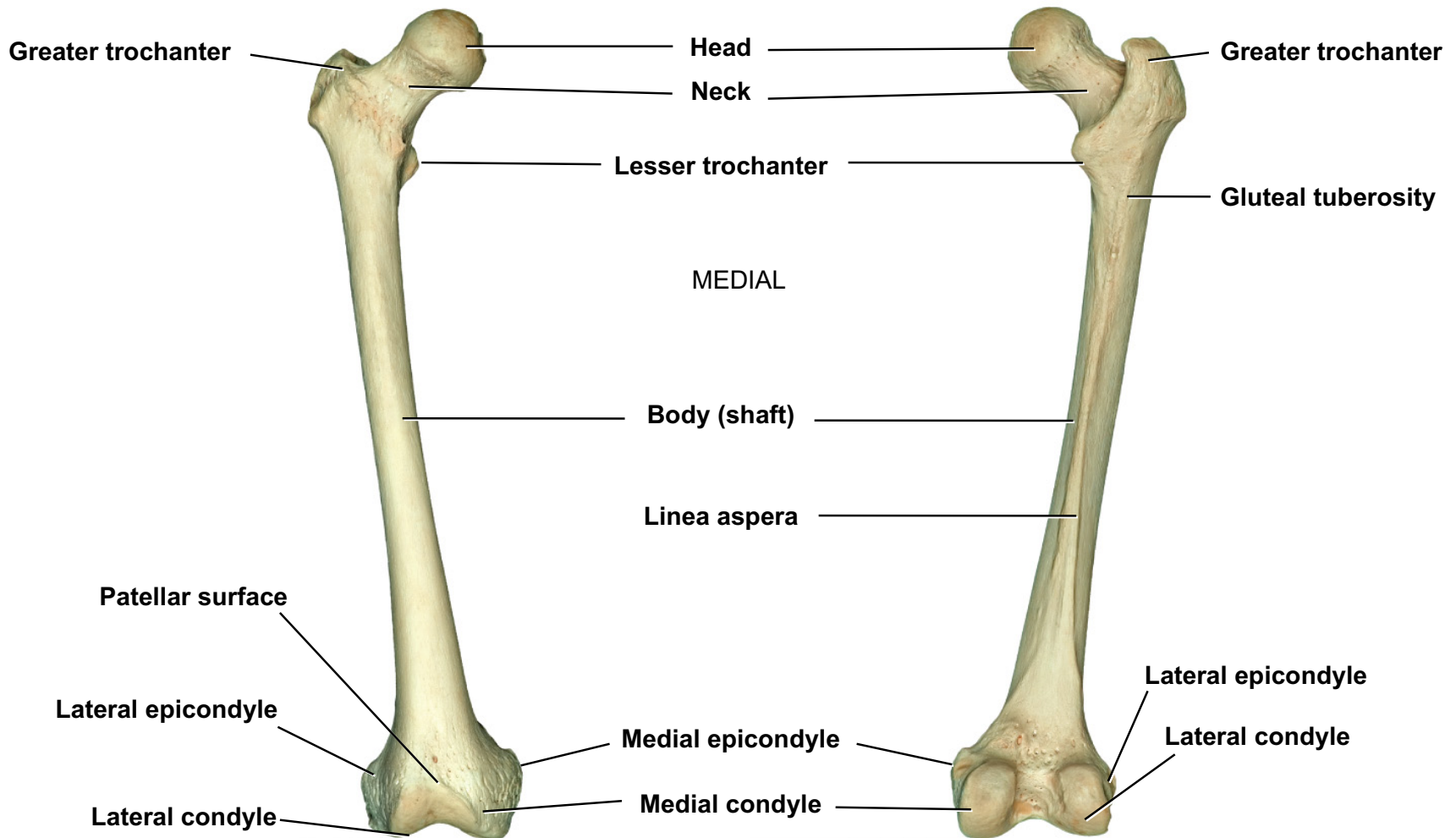

# Femur Bone Features Anterior View



**ANTERIOR**



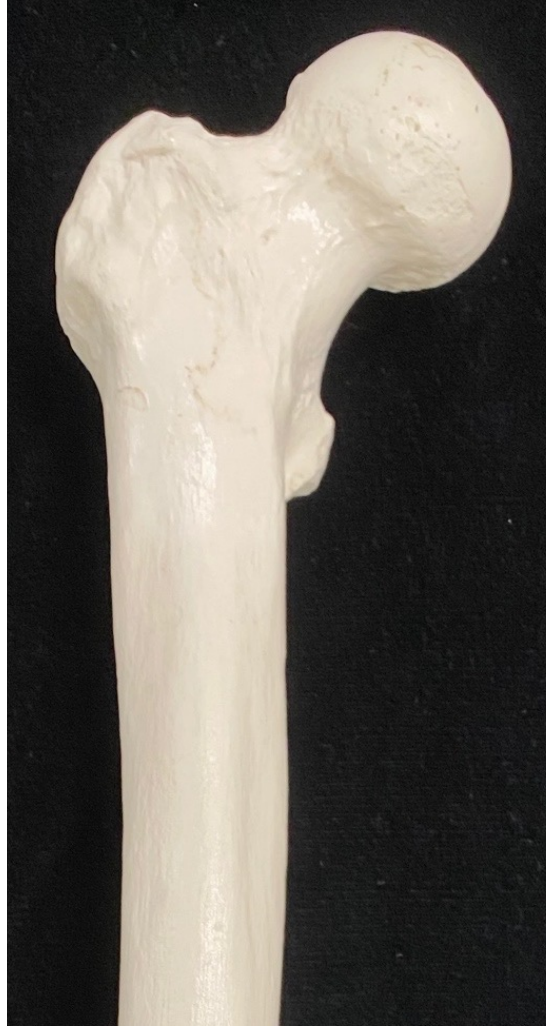

**ANTERIOR Proximal End**



**ANTERIOR Distal End**



# Femur Bone Features Posterior View



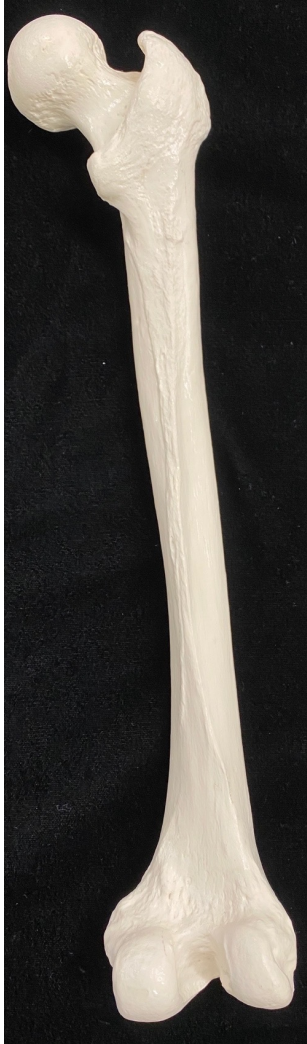

**POSTERIOR**

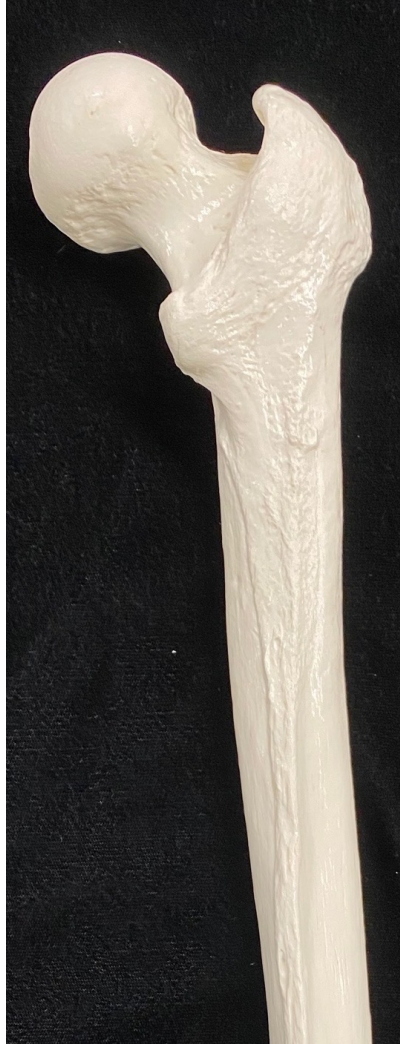

**POSTERIOR Proximal End**



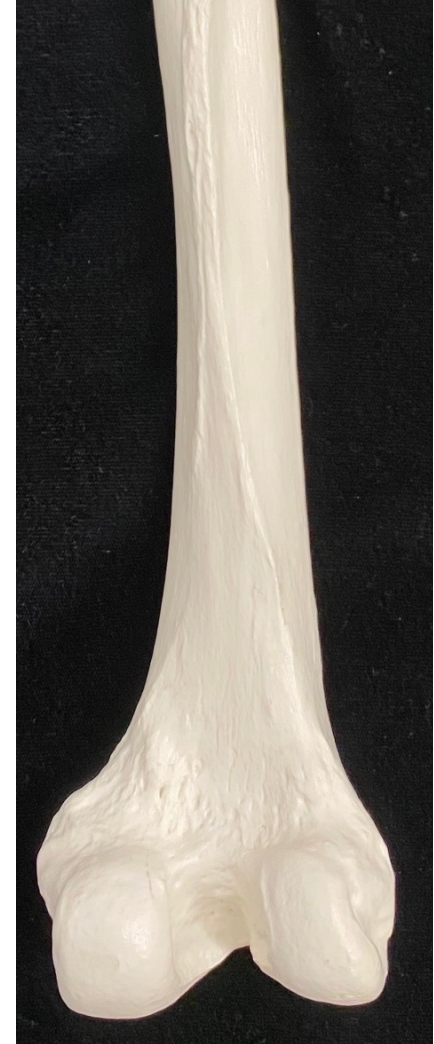

**POSTERIOR Distal End**

# Patella

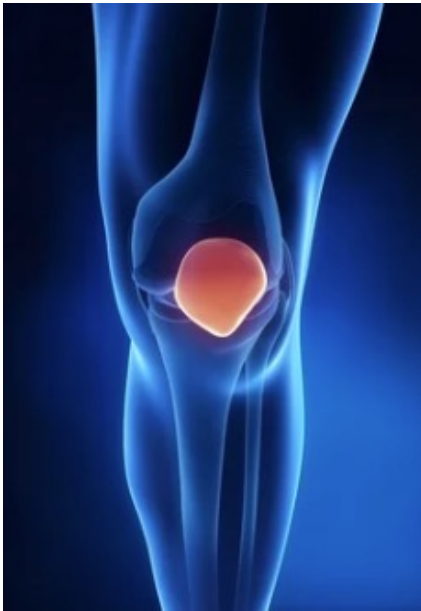

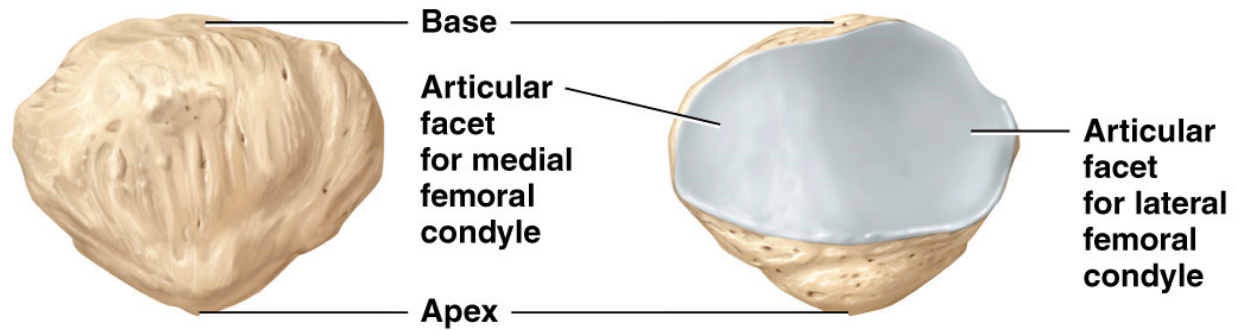

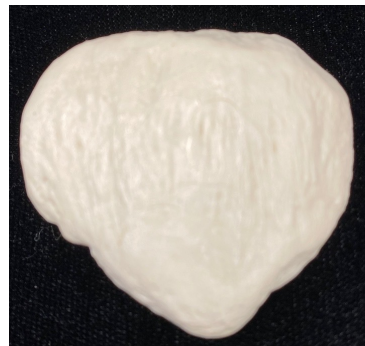

**ANTERIOR**



**POSTERIOR**

# KNEE: Patella (Sesamoid Bone)



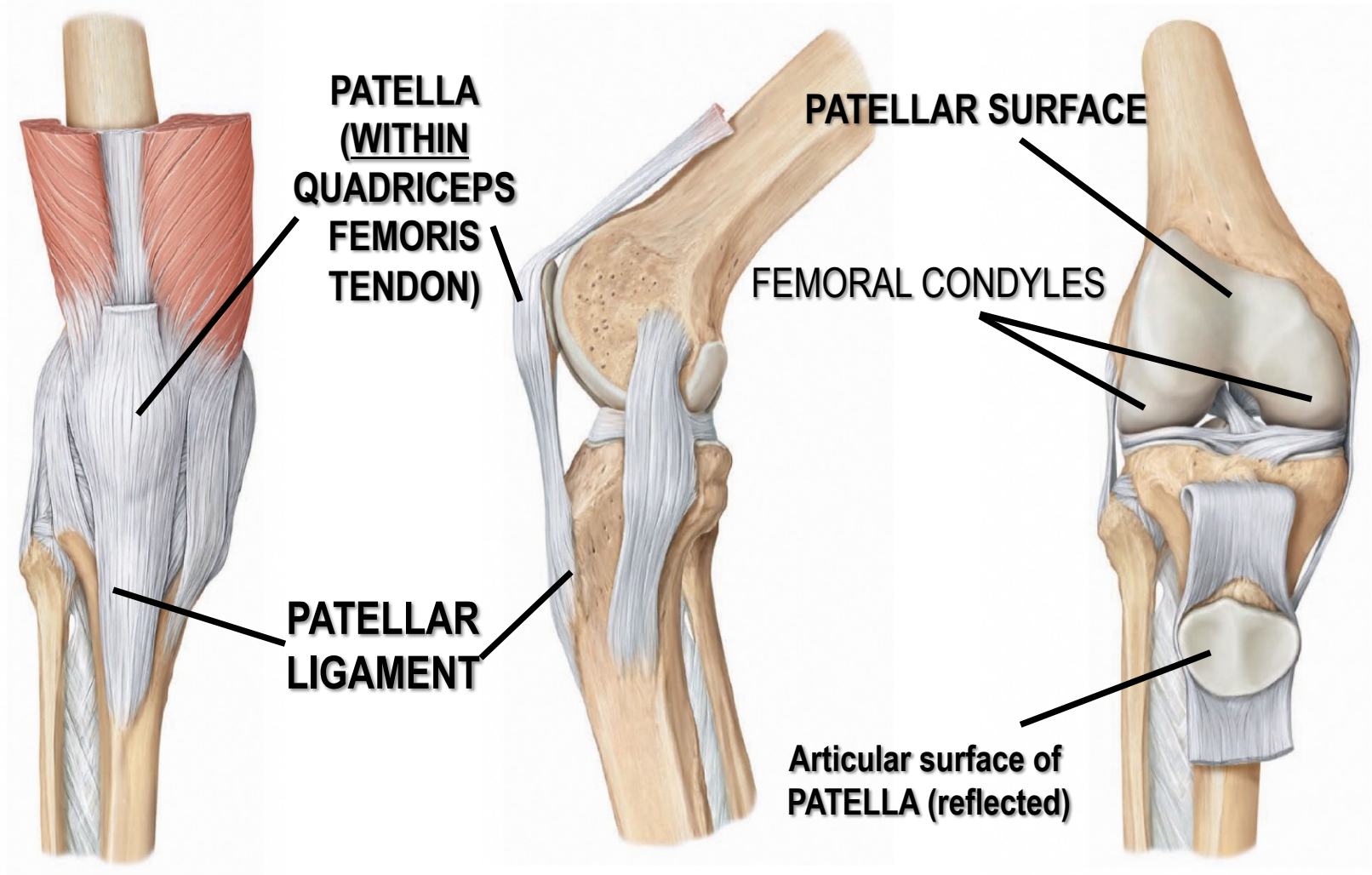

ANTERIOR

With permission freepik.com

MEDIAL

ANTERIOR